S100

Desmoplastic Malignant Melanoma

Pearls



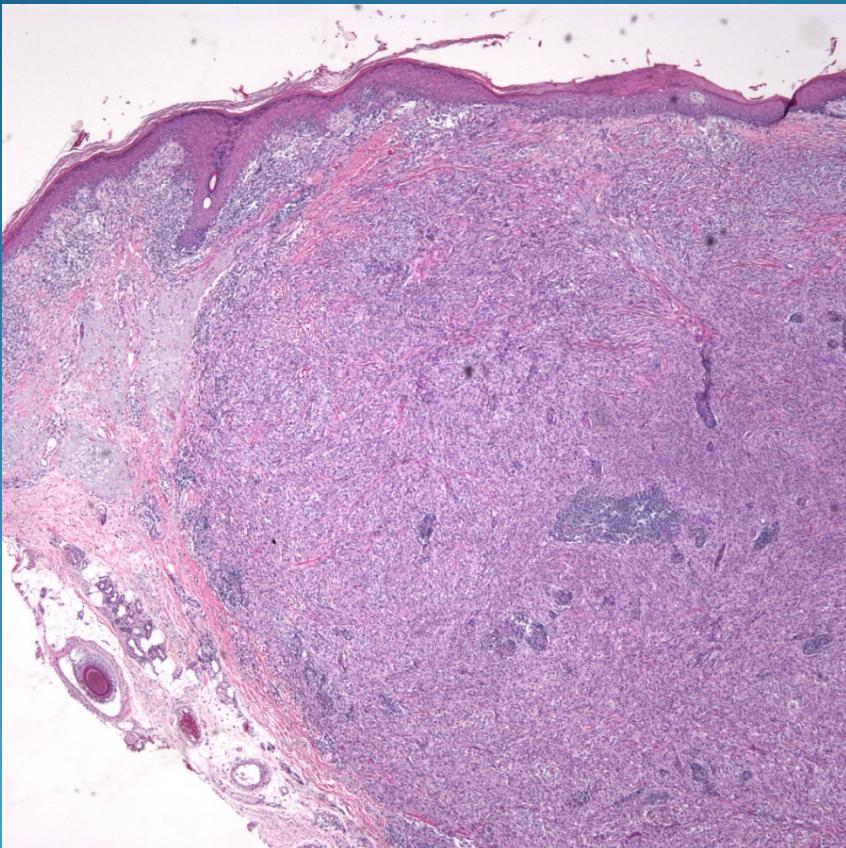

- Expansile nodule of pleomorphic spindle cells, generally lacking melanin pigmentation
- May observe malignant junctional component
- Scattered lymphoid aggregates
- Confirm with IHC, S100+ but may be HMB45 and MelanA negative